

Imaging alveolar–capillary gas transfer using hyperpolarized ^{129}Xe MRI

Bastiaan Driehuys[†], Gary P. Cofer, Jim Pollaro, Julie Boslego Mackel, Laurence W. Hedlund, and G. Allan Johnson

Center for In Vivo Microscopy, Duke University Medical Center, Durham, NC 27710

Communicated by William Happer, Princeton University, Princeton, NJ, October 4, 2006 (received for review January 12, 2006)

Effective pulmonary gas exchange relies on the free diffusion of gases across the thin tissue barrier separating airspace from the capillary red blood cells (RBCs). Pulmonary pathologies, such as inflammation, fibrosis, and edema, which cause an increased blood–gas barrier thickness, impair the efficiency of this exchange. However, definitive assessment of such gas-exchange abnormalities is challenging, because no methods currently exist to directly image the gas transfer process. Here we exploit the solubility and chemical shift of ^{129}Xe , the magnetic resonance signal of which has been enhanced by 10^5 with hyperpolarization, to differentially image its transfer from the airspaces into the tissue barrier spaces and RBCs in the gas exchange regions of the lung. Based on a simple diffusion model, we estimate that this MR imaging method for measuring ^{129}Xe alveolar–capillary transfer is sensitive to changes in blood–gas barrier thickness of $\approx 5 \mu\text{m}$. We validate the successful separation of tissue barrier and RBC images and show the utility of this method in a rat model of pulmonary fibrosis where ^{129}Xe replenishment of the RBCs is severely impaired in regions of lung injury.

diffusing capacity | fibrosis | gas exchange | blood–gas barrier

The exchange of gases in the lung requires ventilation, perfusion, and the diffusion of gases across the blood–gas barrier of the alveoli. Although pulmonary ventilation (1, 2) and perfusion (3, 4) can be examined by a variety of imaging techniques, currently no methods exist to image alveolar–capillary gas transfer. Yet certain pulmonary pathologies such as inflammation, fibrosis, and edema may initially have a predominant effect on the gas exchange process but not on ventilation or perfusion. The degree to which such “diffusion block” (5) is present or absent is difficult to determine (6). In healthy alveoli, the harmonic mean thickness [as defined by Weibel (7)] of the blood–gas barrier is $0.77 \mu\text{m}$ and oxygen traverses this space in less than 1 ms, saturating the red blood cells (RBCs) in tens of milliseconds. However, in regions where the barrier is thickened, oxygen cannot diffuse across it fast enough to saturate the RBCs before they exit the gas exchange region [750 ms in humans (5), 300 ms in rats (8)]. A method to noninvasively and directly image alveolar–capillary gas transfer could be very useful to both diagnose and study interstitial lung diseases.

Three properties make ^{129}Xe uniquely suited for MRI of pulmonary gas exchange. First, xenon is soluble in the pulmonary tissue barrier and RBC compartments. Second, ^{129}Xe resonates at three distinct frequencies in the airspace, tissue barrier, and RBC compartments. Third, the ^{129}Xe magnetic resonance signals can be enhanced $\approx 10^5$ times by hyperpolarization (9) making it possible to image this gas at resolutions approaching proton MRI. When ^{129}Xe is inhaled and enters the alveolar airspaces, a small fraction is absorbed by the moist epithelial surface. The atoms diffuse across the tissue barrier and their concentration in the RBCs in the capillaries equilibrates with that in the airspace. The atoms continue to exchange among all three compartments before those in the RBCs and plasma are carried away by circulation. ^{129}Xe in the alveolar epithelium, interstitium, capillary endothelium, and plasma resonates at a frequency 197 ppm (4.64 kHz at 2 T) from the gas reference frequency at 0 ppm (10). Because these tissues lie between the airspace and RBCs, we refer to this compartment as the “barrier” resonance. As ^{129}Xe leaves the barrier and reaches the

RBCs, its frequency shifts to 211 ppm from the gas frequency (11); we refer to this as the “RBC” resonance. Collectively, we refer to the 197- and 211-ppm signals as the “dissolved phase,” consistent with published literature (8, 12). Fig. 1A shows schematically the airspace, pulmonary endothelium, interstitial space, capillary endothelium, plasma, and RBCs along with the associated ^{129}Xe resonance frequencies.

Ruppert *et al.* (12) first used dynamic spectroscopy to observe the replenishment of ^{129}Xe signal in the barrier and RBC compartments of the lung after magnetization therein was destroyed by a frequency-selective radio rf pulse (12). Unlike conventional proton MRI, once the hyperpolarized (HP) noble gas atoms are depolarized, thermal repolarization by the static magnetic field is negligible and thus as probes, become silent. The dissolved phase signals are only replenished by fresh airspace ^{129}Xe magnetization diffusing back into these compartments; this occurs in ≈ 30 – 40 ms in a healthy lung. Such replenishment of dissolved magnetization is depicted in Fig. 1B. Mansson *et al.* (8) used this spectroscopic technique to show that the time constants for the barrier and RBC signal replenishment were significantly increased in rat lungs exposed to the inflammatory agent, lipopolysaccharide. Recently, Abdeen *et al.* (13) used similar methods to observe reduced gas transfer in lung inflammation induced by *Stachybotrys chartarum* instillation.

The aspect of ^{129}Xe gas exchange that should be most sensitive to blood–gas barrier health status, however, is the time it takes ^{129}Xe to reach the RBCs. To exhibit the RBC resonance, ^{129}Xe must first traverse the tissue barrier separating RBCs from the airspace, thus delaying the RBC signal appearance. The time constant for ^{129}Xe diffusion across the tissue barrier can be estimated as $\tau \approx \Delta L_{\text{db}}^2/2D$, where ΔL_{db} is the barrier thickness, and D is the Xe diffusion coefficient. In a healthy subject with a tissue barrier thickness of $\approx 1 \mu\text{m}$, and $D \approx 0.33 \times 10^{-5} \text{cm}^2 \text{s}^{-1}$ (14), ^{129}Xe transit takes only 1.5 ms. This delay is short compared with MR imaging repetition rates (TR) of 5–10 ms and therefore is difficult to observe. However, because diffusing time scales as the square of the barrier size, a thickness increase to $5 \mu\text{m}$ would delay the appearance of the RBC resonance by 40 ms, a time scale more easily probed.

A detailed 1D model of the ^{129}Xe replenishment dynamics with increasing blood–gas barrier thickness is available in *Supporting Text*, which is published as supporting information on the PNAS web site. Using this model, Fig. 1C and D illustrate the replenishment of the barrier and RBC signals for slightly increased barrier thicknesses ranging from 1 to $7.5 \mu\text{m}$. These replenishment curves assume a capillary diameter of $8 \mu\text{m}$, a Xe diffusion coefficient of $0.33 \times 10^{-5} \text{cm}^2 \text{s}^{-1}$ (14), and a hematocrit fraction of 0.5. The delayed replenishment of the RBC

Author contributions: B.D., L.W.H., G.A.J., and G.P.C. designed research; B.D., G.P.C., J.P., and J.B.M. performed research; B.D., J.B.M., and L.W.H. analyzed data; and B.D., L.W.H., and G.A.J. wrote the paper.

The authors declare no conflict of interest.

Abbreviations: RBC, red blood cell; TR, repetition rate; XTC, xenon polarization transfer contrast; XACT, xenon alveolar capillary transfer imaging; HP, hyperpolarized.

[†]To whom correspondence should be addressed. E-mail: bastiaan.driehuys@duke.edu.

© 2006 by The National Academy of Sciences of the USA

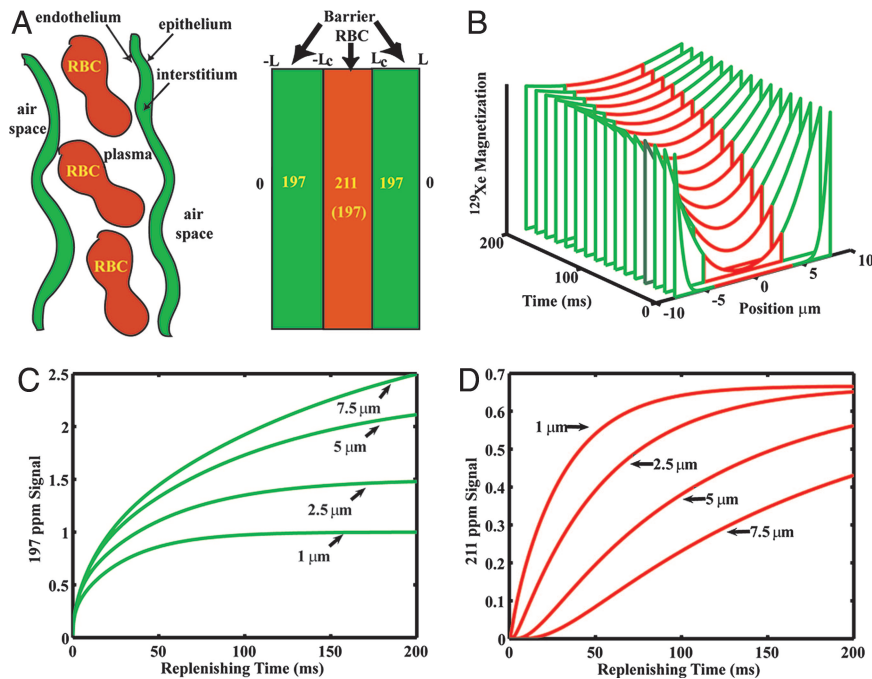

Fig. 1. 1D model of gas transfer and signal replenishment in the barrier tissue and RBCs. (A) Simplified depiction of the alveolar capillary unit and corresponding ^{129}Xe NMR resonance frequencies in air-space, barrier, and RBCs. (B) Replenishing of the ^{129}Xe magnetization profile across the entire tissue block including barrier (green) and RBC (red). (C) Replenishing of the barrier signal (197 ppm) for barrier thicknesses ranging from 1–7.5 μm , assuming $D_{\text{Xe}} = 0.33 \times 10^{-5} \text{ cm}^2 \cdot \text{s}^{-1}$. (D) Replenishing of the RBC signal (211 ppm) for the same range of barrier thickness and constant capillary diameter of 8 μm . As barrier thickness increases, return of the RBC signal is delayed.

resonance with a thickened tissue barrier is apparent in Fig. 1D. By contrast, the barrier replenishment depicted in Fig. 1C is not drastically affected, although the signal amplitude of the thicker barrier is larger due to increased tissue volume.

Because the predicted RBC replenishment delay is a spatially localized phenomenon in injured lungs, the effect has not been observed in the whole-lung ^{129}Xe dynamic spectroscopy studies performed to date (8, 13). Adjacent regions of healthy lung would always contribute rapid RBC signal replenishment to the spectrum, thus obscuring RBC delay. RBC replenishment delay can only be observed by imaging the ^{129}Xe replenishment in tissue barrier and RBC at sufficient resolution to differentiate regions of barrier thickening from healthy lung.

Imaging ^{129}Xe in the dissolved phase in the lung is significantly more challenging than imaging ^{129}Xe in the airspaces. First, the lung tissue volume is only $\approx 10\%$ that of the airspace volume (15) and further, the solubility of Xe in lung tissues is only $\approx 10\%$ (16, 17), leading to dissolved phase signals that are no more than 1% of the airspace signal. Second, once ^{129}Xe is dissolved in the lung tissue, the transverse relaxation time T_2^* is reduced from 20 ms to ≈ 2 ms, requiring the use of submillisecond echo times and higher bandwidth. Third, is the need to separately image ^{129}Xe in the three different frequency compartments to elucidate the exchange dynamics.

To date, only Swanson *et al.* (18) have directly imaged ^{129}Xe in the dissolved phase of the lung by using chemical-shift imaging. Their use of a 30° flip angle and a repetition time of 428 ms ensured that ^{129}Xe signal was grossly localized to the thorax but not specifically to the gas-exchange regions of the lung. An alternate imaging method that retains higher spatial resolution while indirectly probing the gas-exchange process is called xenon polarization transfer contrast (XTC). This method uses the attenuation of airspace ^{129}Xe signal after rf irradiation of the dissolved phase ^{129}Xe frequencies to indirectly map ^{129}Xe gas exchange between airspace and dissolved phase (19). XTC has been shown to be sensitive to increases in tissue density resulting from atelectasis, for example (14), but does not distinguish the ^{129}Xe signal originating from the barrier and RBC compartments.

In this paper, we present a method for efficient differential imaging of ^{129}Xe in the airspace, barrier and RBC compartments of

the lung with 16-fold higher resolution than was previously attained (18). Furthermore, by confining imaging to the gas-exchange regions of the lung and separating out barrier and RBC compartments, we gain specific sensitivity to pulmonary gas transfer. We validate the differential imaging of RBC and barrier compartments using a rat model of pulmonary fibrosis. We refer to this method as xenon alveolar capillary transfer imaging or XACT.

Method Overview

^{129}Xe Imaging. The dissolved ^{129}Xe was imaged by using radial encoding (20, 21) to overcome its short T_2^* . To differentiate ^{129}Xe in the barrier and RBC compartments, we use a variant of the Dixon technique originally developed to separate fat and water MR images (22). Dixon imaging exploits the slight difference in the transverse-plane precession frequency of two resonances to image them at a predicted phase shift. We image dissolved-phase ^{129}Xe replenishment by using a frequency-selective pulse that excites both the 197- and 211-ppm resonances but not the gas-phase resonance at 0 ppm. Once in the transverse plane, the 211-ppm magnetization processes 330 Hz faster (at 2 T) than the 197-ppm resonance. We allow this phase evolution to occur just long enough for the 211-ppm spins to accumulate 90° of phase relative to the 197-ppm spins. Then the imaging gradients are turned on to encode the image. The scanner-receiver phase is set so that the 211-ppm resonance contributes to the in-phase image and the 197-ppm to the out-of-phase image (23).

Experimental Protocol. Experiments were performed by using Fischer 344 rats weighing 170–200 g (Charles River Breeding Laboratories, Raleigh NC). Our imaging protocol consisted of a high-resolution, $(0.31 \times 0.31\text{-mm}^2)$ ventilation image, a phase-sensitive barrier/RBC replenishment image $(1.25 \times 1.25 \text{ mm}^2)$, and dynamic ^{129}Xe spectroscopy. We used nine animals, seven with unilateral fibrosis induced by bleomycin instillation, one healthy control, and one sham instillation with saline. Animals were imaged 5–15 days after treatment, when a thickened tissue barrier was present in the treated animals.

Results

Fig. 2 shows images of ^{129}Xe in the airspaces, tissue barrier, and RBC in a left lung sham-instilled rat (#2) and a rat with left-lung

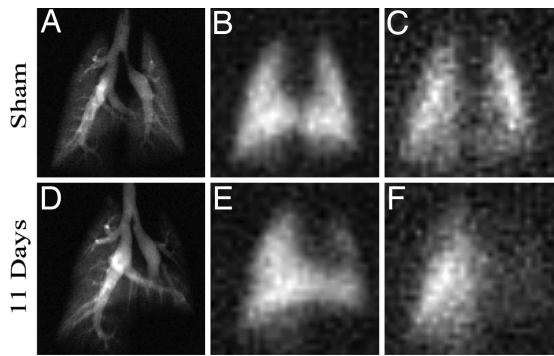

Fig. 2. Comparison of ^{129}Xe images in sham left-lung instilled animal no. 2 (A–C) vs. injured animal no. 5 with left-lung fibrosis 11 days postinstillation (D–F). (A) Airspace image in sham. (B) Barrier image in sham. (C) RBC image in sham. (D) Airspace image in injured animal. (E) Barrier image in injured animal. (F) RBC image in injured animal. Most notable is the nearly complete absence of ^{129}Xe -RBC intensity in the injured left lung of the diseased animal (F), indicating that ^{129}Xe does not reach the RBCs on the 50-ms image acquisition time scale, likely resulting from increased diffusion barrier thickness. However, note that the barrier images (B and E) closely match the corresponding airspace images (A and D).

fibrosis (#5) imaged 11 days postbleomycin instillation. Most notable is the nearly complete absence of ^{129}Xe RBC replenishment in the injured left lung (Fig. 2F), whereas barrier replenishment appears closely matched to the airspace image. The close match of barrier image area with airspace image area was noted in all studies. The mismatching of RBC image area with barrier area was a hallmark finding in all injured lungs. Absence of RBC replenishment is consistent with thickening of the tissue barrier to $>5\ \mu\text{m}$. Note also that the area of the left fibrotic lung is reduced on the airspace image (Fig. 2D), whereas the right lung exhibits increased area due to compensatory hyperinflation, a finding noted in all seven bleomycin-treated animals.

Fig. 3 shows H&E-stained sections from a control left lung of rat #8 and the bleomycin-instilled left lung of rat #5 shown in Fig. 2. Thickened alveolar septa are clearly visible in the treated compared with the control lung. Areas of septal thickening and increased collagen deposition were observed throughout the injured lung of

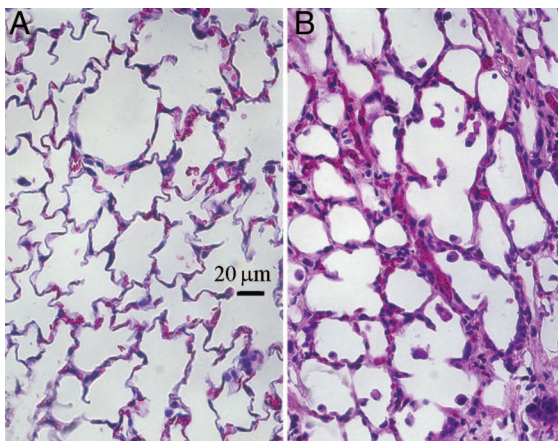

Fig. 3. H&E-stained histology. (A) Control left lung from right-lung instilled animal no. 8. (B) Damaged left lung from bleomycin-instilled animal no. 5. This specimen showed clear thickening of the alveolar septa compared with the control lung, which could reasonably explain the observed reduction in ^{129}Xe replenishment in the RBC compartments. Such thickening was seen throughout the treated lung in this and all other treated animals.

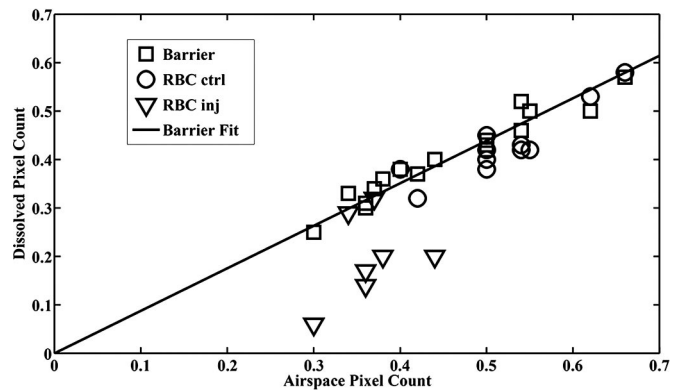

Fig. 4. Ratio of normalized ^{129}Xe pixel count in barrier and RBC images vs. pixel count in the airspace images in each lung. Pixel counts were separated by right and left lung to take into account reduced lung volume in injured lungs and to allow one lung to serve as a control. A strong correlation ($R^2 = 0.93$) is seen between barrier and airspace pixel counts, as would be expected, because they are directly adjacent. The regression line is a fit to all of the barrier pixel counts in injured and uninjured lungs. In injured lungs, the RBC pixel count fell well below the regression line in five of seven lungs, whereas in control lungs, the RBC pixel count fell on the regression line.

this rat and were representative of injured lungs of all bleomycin-treated rats. The histological findings and RBC/barrier mismatch found in the images are summarized in Table 2, which is published as supporting information on the PNAS web site.

In Fig. 4, we plot the barrier and RBC pixel counts against the airspace pixel counts for the right and left lungs of all animals. Barrier pixel counts closely matched the airspace pixel counts in both control and injured lungs with a slope of 0.88 ± 0.02 ($R^2 = 0.93$), represented by the regression line. The less-than-unity slope is a result of counting the extrapulmonary airways in the airspace image and the smaller average lung volume during dissolved phase imaging, which was performed over the entire breathing cycle, vs. airspace imaging, which was performed at held breath after full inspiration. The matching is consistent with the tissue-barrier compartment being immediately adjacent to the airspace compartment. By contrast, the RBC pixel counts in injured lungs correlated poorly with airspace counts ($R^2 = 0.14$). RBC pixel counts in control lungs correlated well with the airspace counts ($R^2 = 0.83$). Two animals with right lung injury (#7 and #9) showed no measurable RBC/barrier mismatch. In these animals, it appears bleomycin instillation obstructed ventilation to the injured lung region, preventing ^{129}Xe from reaching it.

Representative data acquired by dynamic spectroscopy are illustrated in Fig. 5, which compares spectra from a control rat and from a rat 5 days after right-lung injury. Although the shapes of the replenishment curves were indistinguishable between the healthy and treated rats, the ratio of saturation RBC signal to barrier signal was dramatically different. The control animal showed an RBC/barrier = 0.92 vs. the injured animal with RBC/barrier = 0.57. Thus, the RBC/barrier ratio derived from spectroscopy performed on short replenishment timescales (0–200 ms) may be sensitive to alveolar-capillary gas transfer, although it lacks the spatial specificity of imaging.

A hallmark feature of the XACT technique is that regions showing barrier signal, but no RBC signal (RBC/barrier mismatch), corresponded to regions of barrier thickening found on histology. Thus, RBC/barrier ratios represent a simple and useful means of quantifying and comparing degrees of injury from the images. Table 1 summarizes the RBC/barrier ratios derived from imaging and spectroscopy in all of the animals studied. The image-derived RBC/barrier ratio in injured lungs of 0.59 ± 0.24 was significantly reduced ($P = 0.002$) compared to the 0.95 ± 0.10 ratio

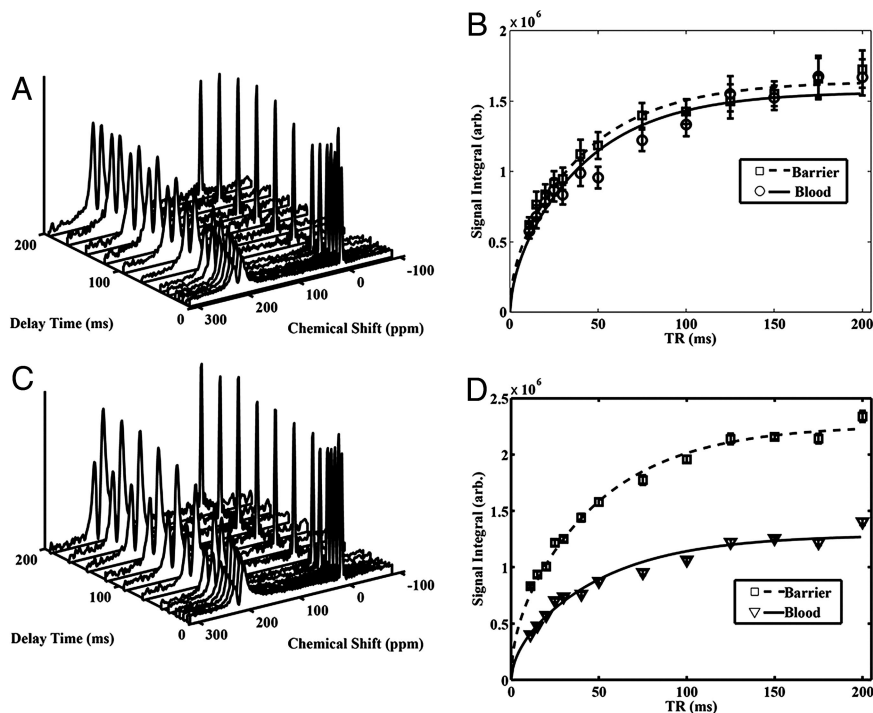

Fig. 5. Dynamic spectroscopy of ^{129}Xe replenishment into the barrier and RBC compartments covering the entire lung of both a healthy control (no. 1) and right-lung-injured (no. 9) rat, 5 days postinstillation. (A) Dynamic spectra in control animal. (B) Fit of barrier and RBC signal replenishment in control animal. (C) Dynamic spectra in injured rat. (D) Fit of barrier and RBC signal replenishment in injured rat. Note that the ratio of RBC/barrier signal at saturation is markedly diminished in the injured animal (D) vs. the control animal (B).

in control lungs. The spectroscopy-derived RBC/barrier ratio was 0.69 ± 0.12 in treated animals was also significantly reduced from the RBC/barrier ratio of 0.87 ± 0.14 ($P = 0.02$) determined from five healthy control rats (not shown). We postulate that there should be correspondence between the RBC/barrier ratios derived from the images and spectra in a given animal, because spectra simply represent a collapse of the phase-sensitive image into its spectral components. Close correspondence was observed in seven of the nine rats studied with the exception of the two rats, previously discussed, whose ventilation was blocked in regions of injury (#7 and #9). In these animals, the whole lung image-derived RBC/barrier ratio appeared normal, whereas the spectroscopy-derived ratio was markedly reduced. This discrepancy is not fully understood but could be a result of spectroscopy being performed at full inspiration when capillary blood volume would be reduced in injured areas.

Discussion

An important assumption about our imaging method is that the barrier/RBC images represent dissolved-phase ^{129}Xe and are not a product of airspace ^{129}Xe signal contamination. Three pieces of evidence bolster this case. First, the gas-phase signal is nearly 5 kHz away from the barrier/RBC resonances where the scanner is tuned.

In radial imaging, such off-resonant artifacts manifest themselves as a halo around the primary image (20), and no such halo is observed. Second, we note the absence of the major extrapulmonary airways from the dissolved-phase images. Their presence would indicate a signal from the gas. Their absence verifies that Xe gas is not significantly absorbed by these conducting airways (19), when lung tissue density, xenon solubility, and image acquisition parameters are taken into consideration, the dissolved-phase image resolution ($1.25 \times 1.25 \text{ mm}^2$) and signal-to-noise ratio (6.8 ± 2) achieved are exactly as expected given the achievable airspace image resolution ($0.31 \times 0.31 \text{ mm}^2$) and SNR (9.1 ± 2).

Another issue in interpreting the data is the degree to which the tissue barrier and RBC compartments have been completely separated in the images. The most compelling evidence for this separation is the clearly reduced ^{129}Xe RBC signal in the injured lungs compared with the presence of RBC signal in control and sham-treated animals, an observation entirely consistent with predictions of the diffusion model. Meanwhile, the area of barrier compartment images always closely matched the area of airspace images, as expected given that these compartments are directly adjacent in the alveoli. However, we cannot rule out some residual overlap of the RBC/barrier signal in the images. The XACT method assumes that all phase differences are purely due to chemical shift differences from ^{129}Xe in barrier vs. RBC compartments. However, imperfect magnetic field homogeneity across the image would also cause phase shifts that could confound the method. For example, we do not observe significant RBC image intensity in the right accessory lobe of the uninjured lungs (see Fig. 2C). ^{129}Xe in this lobe may experience a slight reduction in magnetic field due to its proximity to the heart. This would cause the phase of the RBC signal to be retarded toward the barrier signal and the phase of the barrier signal to be retarded such that it subtracts from the RBC signal. These undesired phase shifts could be corrected using a phase-sensitive image of the airspace to map the field distortions. Because the airspace image results from a single resonance, any observed phase fluctuations are attributable only to magnetic field inhomogeneity.

A third consideration is whether the reduced RBC signals could result from shortened ^{129}Xe relaxation times T_1 , T_2 , or T_2^* postinjury

Table 1. RBC/barrier ratios from imaging and spectroscopy

Animal/status		RBC/barrier ratio			
ID	Injury/days	Injured lung	Control lung	Whole	Spectra
1	Control	NA	0.95	0.96	0.92
2	LL 15 Sham	0.88	0.94	0.92	0.84
3	LL 15	0.51	0.88	0.70	0.81
4	LL 13	0.55	1.02	0.85	0.78
5	LL11	0.45	1.06	0.83	0.83
6	LL 8	0.25	0.85	0.65	0.67
7	RL 15	0.89	1.01	0.95	0.69
8	RL 7	0.56	0.80	0.71	0.51
9	RL 5	0.93	1.03	0.99	0.57

Dynamic Spectroscopy Procedure. Dynamic spectra measuring ^{129}Xe replenishment of both lungs were acquired with TR values ranging from 11 to 200 ms. We used 90° excitation pulses of 1.05-ms duration centered at 204 ppm to simultaneously read and destroy the ^{129}Xe magnetization in the 197- and 211-ppm compartments. We acquired 256 points per spectrum at a bandwidth of 15 kHz ($32\text{-}\mu\text{s}$ dwell time). The bandwidth of the 1.05-ms sinc pulse excited the barrier and RBC resonances with a 90° flip and a 0.15° flip to the airspace ^{129}Xe to provide the 0-ppm reference frequency. Spectra were recorded by using TR values of 11, 15, 20, 30, 40, 50, 75, 100, 125, 150, 175, and 200 ms. For each TR value, the maximum number of spectra was acquired during the 200-ms breath-hold, averaged over five breaths. The first spectrum of each breath-hold period was discarded, because it resulted from 800 ms of replenishment rather than the specified TR period. The raw data for each spectrum were line-broadened (25 Hz), baseline-corrected, Fourier-transformed, and fit by using routines written in the MATLAB environment (MathWorks, Natick, MA). Curve fitting of the real and imaginary spectra before phase correction enabled us to extract the amplitudes, frequencies, line-widths, and phases of each resonance. This information was used to set the receiver frequency and phase to ensure that in subsequent barrier/RBC imaging, the imaginary channel contained the ^{129}Xe -barrier image, and the real channel contained the ^{129}Xe -RBC image. The dynamic replenishment of the dissolved signals vs. TR was fit using the equations described in *Supporting Text* to extract the saturation amplitudes of the barrier and RBC resonances.

Barrier/RBC ^{129}Xe Replenishment Imaging Procedure. Nonslice-selective ^{129}Xe images of the barrier and RBC compartments were acquired by using 2D radial projection encoding with a TR of 50 ms, a 90° flip angle, a field of view of 8 cm, and a grid of 64×64 for a Nyquist resolution limit of $1.25 \times 1.25 \text{ mm}^2$. The combination of a 90° flip angle and a TR of 50 ms made the images sensitive to tissue barrier thickening of $\approx 5 \mu\text{m}$. A 1.2-ms sinc pulse centered on the 211-ppm RBC resonance was used to excite only the 197- and 211-ppm resonances and not the airspace ^{129}Xe . This minimum pulse duration yielding no detectable 0-ppm signal was determined by using phantoms containing only gas-phase HP ^{129}Xe . An imaging bandwidth of 15 kHz ensured that radial encoding lasted 2 ms, similar to T_2^* decay. K space was overfilled by using 2,400 frames acquired throughout the ventilation cycle to maximize signal averaging from the barrier/RBC compartments. Thus, the dissolved phase image required 120 breaths (2 min) to acquire. To discriminate the 197- and 211-ppm resonance, the echo

time was calculated according to $TE_{90} = 1/4\Delta f$. At 2 T, we calculate $TE_{90} = 755 \mu\text{s}$ for the 211-ppm RBC and 197-ppm barrier resonances. Empirically, however, we determined TE_{90} by using whole-lung spectroscopy and found that the optimal value was closer to 860–940 μs , varying slightly in each animal. The slight discrepancy between calculated and empirical echo times is not fully understood but might be due to the long duration of the rf pulse, compartmental exchange of ^{129}Xe during the rf pulse, or field inhomogeneity over the entire lung.

Histology. After imaging, rats were killed with a lethal dose of pentobarbital (Nembutal, Abbott Labs). Lungs were instilled *in situ* with 10% formalin at 25-cm H_2O for 30 min, extracted, and then immersed in 10% formalin. The lungs were processed for conventional histology and stained with H&E and Masson's Trichrome for collagen. Slides were evaluated for signs of fibrosis (thickened alveolar septa and deposition of collagen). We also qualitatively compared the locations and extent of the injury on MR images with corresponding areas on the histology slides to confirm the presence of injured and normal lung. A semiquantitative measure of the fraction of each lung lobe exhibiting bleomycin was determined by visual inspection.

Image Analysis. Images of ^{129}Xe in the airspace, barrier, and RBCs were analyzed by using an automated MATLAB routine to quantify the number of image pixels containing signal. Pixels were considered "on" if they exceeded twice the mean of the background noise. Signal to noise for each image was calculated by dividing the mean value of all of the pixels above threshold with the mean background signal. The unilaterally induced injury made it fruitful to analyze the left and right lungs separately by manually drawing a border between the two lungs of the ventilation image. Because images were 2D, the portion of the right accessory lobe overlapping the left lung was unavoidably counted in the left lung. In each lung, the ratio of signal-containing pixels in RBC and barrier images (RBC/barrier ratio) was taken as the primary measure of gas-transfer efficiency.

We thank Scott Shofer and the late Tom Raidy for discussions, Sally Gewalt for help with phase-sensitive image reconstruction, Boma Fubara for assistance with histology, and Sally Zimney for help preparing this manuscript. This work was performed at the Duke Center for In Vivo Microscopy, a Biomedical Technology Resource Center supported by the National Institutes of Health/National Center for Research Resources (Grant P41 RR005959) and the National Cancer Institute (Grant R24 CA092656), with additional project support provided by the National Heart, Lung, and Blood Institute (Grant R01 HL055348) and GEMI Fund 2005.

- Salerno M, Altes TA, Mugler JP, Nakatsu M, Hatabu H, DeLange EE (2001) *Eur J Radiol* 40:33–44.
- Moller HE, Chen XJ, Saam B, Hagspiel KD, Johnson GA, Altes TA, de Lange EE, Kauczor HU (2002) *Magn Reson Med* 47:1029–1051.
- Garg K, Welsh CH, Feyerabend AJ, Subber SW, Russ PD, Johnston RJ, Durham JD, Lynch DA (1998) *Radiology* 208:201–208.
- Hatabu H, Gaa J, Kim D, Li W, Prasad PV, Edelman RR (1996) *Magn Reson Med* 36:503–508.
- West JB (1995) *Pulmonary Pathophysiology—The Essentials* (Williams & Wilkins, Baltimore, MD).
- Agusti AGN, Roca J, Gea J, Wagner PD, Xaubert A, Rodriguezroisin R (1991) *Am Rev Respir Dis* 143:219–225.
- Weibel ER (1984) *The Pathway for Oxygen—Structure and Function in the Mammalian Respiratory System* (Harvard Univ Press, Cambridge, MA).
- Mansson S, Wolber J, Driehuis B, Wollmer P, Golman K (2003) *Magn Reson Med* 50:1170–1179.
- Albert MS, Cates GD, Driehuis B, Happer W, Saam B, Springer CS, Wishnia A (1994) *Nature* 370:199–201.
- Sakai K, Bilek AM, Oteiza E, Walsworth RL, Balamore D, Jolesz FA, Albert MS (1996) *J Magn Reson Ser B* 111:300–304.
- Albert MS, Balamore D, Kacher DF, Venkatesh AK, Jolesz FA (2000) *NMR Biomed* 13:407–414.
- Ruppert K, Brookeman JR, Hagspiel KD, Driehuis B, Mugler JP (2000) *NMR Biomed* 13:220–228.
- Abdeen N, Cross A, Cron G, White S, Rand T, Miller D, Santyr GE (2006) *Magn Reson Med* 56:255–264.
- Ruppert K, Mata JF, Brookeman JR, Hagspiel KD, Mugler JP (2004) *Magn Reson Med* 51:676–687.
- Parent RA (1992) in *Treatise on Pulmonary Toxicology*, ed Parent RA (CRC Press, Boca Raton, FL), Vol 1.
- Kitani K (1972) *Scand J Clin Lab Invest* 29:167–172.
- Weathersby PK, Homer LD (1980) *Undersea Biomed Res* 7:277–296.
- Swanson SD, Rosen MS, Coulter KP, Welsh RC, Chupp TE (1999) *Magn Reson Med* 42:1137–1145.
- Ruppert K, Brookeman JR, Hagspiel KD, Mugler JP (2000) *Magn Reson Med* 44:349–357.
- Gewalt SL, Glover GH, MacFall JR, Hedlund LW, Johnson GA (1993) *Magn Reson Med* 29:99–106.
- Bergin CJ, Pauly JM, Macovski A (1991) *Radiology* 179:777–781.
- Dixon WT (1984) *Radiology* 153:189–194.
- Bernstein MA, King KF, Zhou XJ (2004) *Handbook of MRI Pulse Sequences* (Elsevier Academic, San Diego, CA).
- Chen XJ, Hedlund LW, Moller HE, Chawla MS, Maronpot RR, Johnson GA (2000) *Proc Natl Acad Sci USA* 97:11478–11481.
- Salerno M, de Lange EE, Altes TA, Truwit JD, Brookeman JR, Mugler JP (2002) *Radiology* 222:252–260.
- Ward ER, Hedlund LW, Kurylo WC, Wheeler CT, Cofer GP, Dewhirst MW, Marks LB, Vujkovic Z (2004) *Int J Radiat Oncol Biol Phys* 58:1562–1569.
- Thrall RS, McCormick JR, Jack RM, McReynolds RA, Ward PA (1979) *Am J Pathol* 95:117–127.
- Driehuis B, Cates GD, Miron E, Sauer K, Walter DK, Happer W (1996) *Appl Phys Lett* 69:1668–1670.
- Chen BT, Brau AC, Johnson GA (2003) *Magn Reson Med* 49:78–88.
- Johnson GA, Cates G, Chen XJ, Cofer GP, Driehuis B, Happer W, Hedlund LW, Saam B, Shattuck MD, Swartz J (1997) *Magn Reson Med* 38:66–71.
- Zhao L, Mulkern R, Tseng CH, Williamson D, Patz S, Kraft R, Walsworth RL, Jolesz FA, Albert MS (1996) *J Magn Reson B* 113:179–183.